**FIGURE 1.13.** Schematic of a coronal section through the right vocal fold, showing tissue layers.



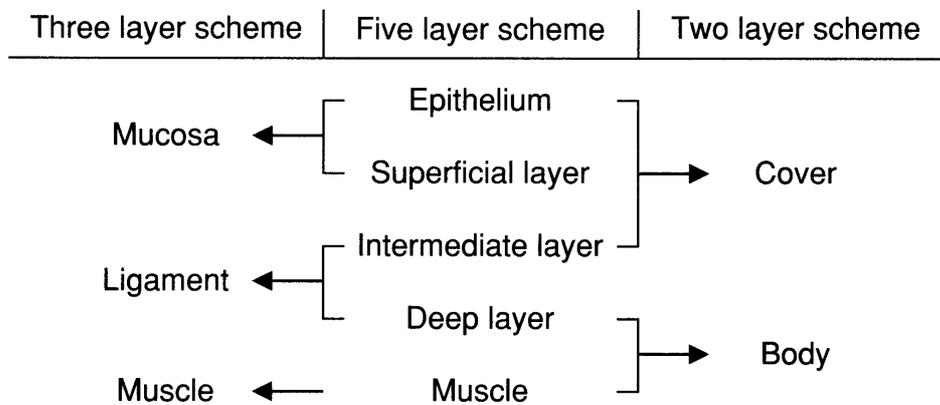

**FIGURE 1.14.** Three different schemes used for labeling the layered structure of the vocal folds.